



B Ghaye

H, 63 ans

Adénocarcinome colique opéré en 2009 T4N0M0

Culminectomie pour métastase en Août 2013

Apparition d'un « poumon blanc » à J1

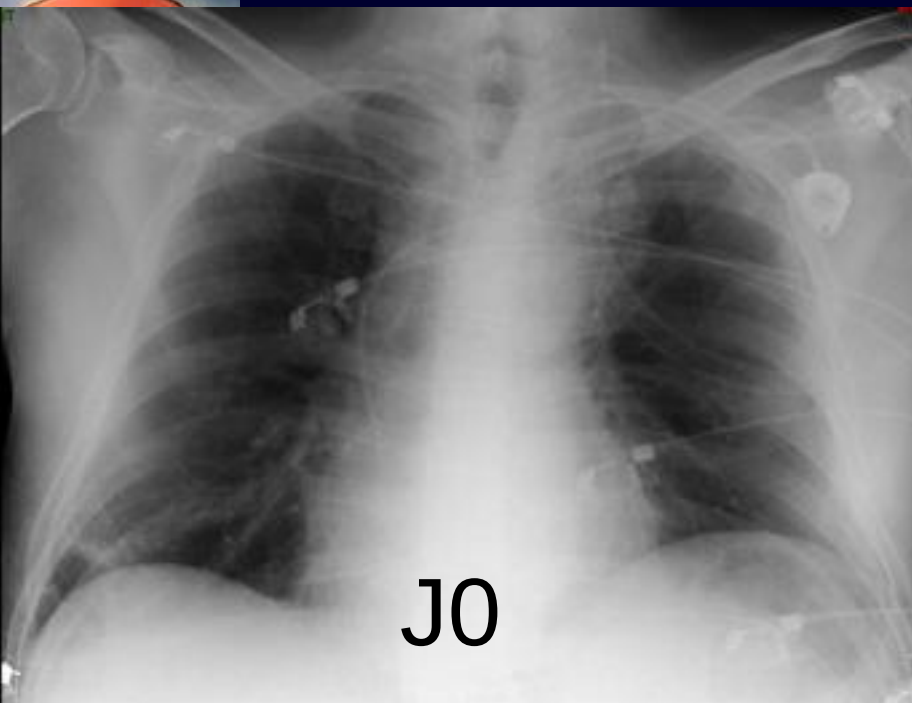

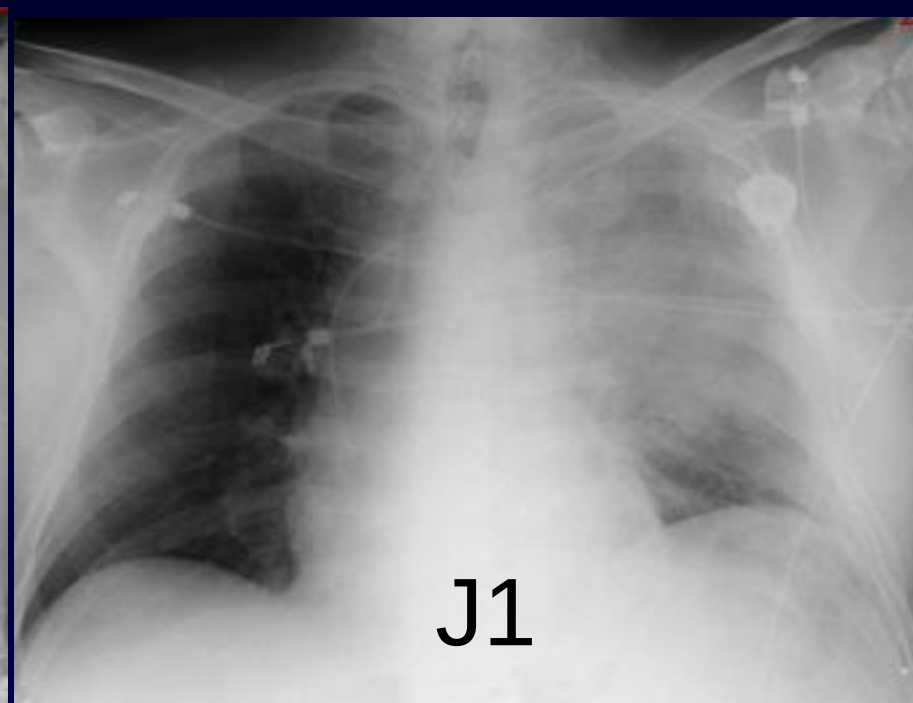

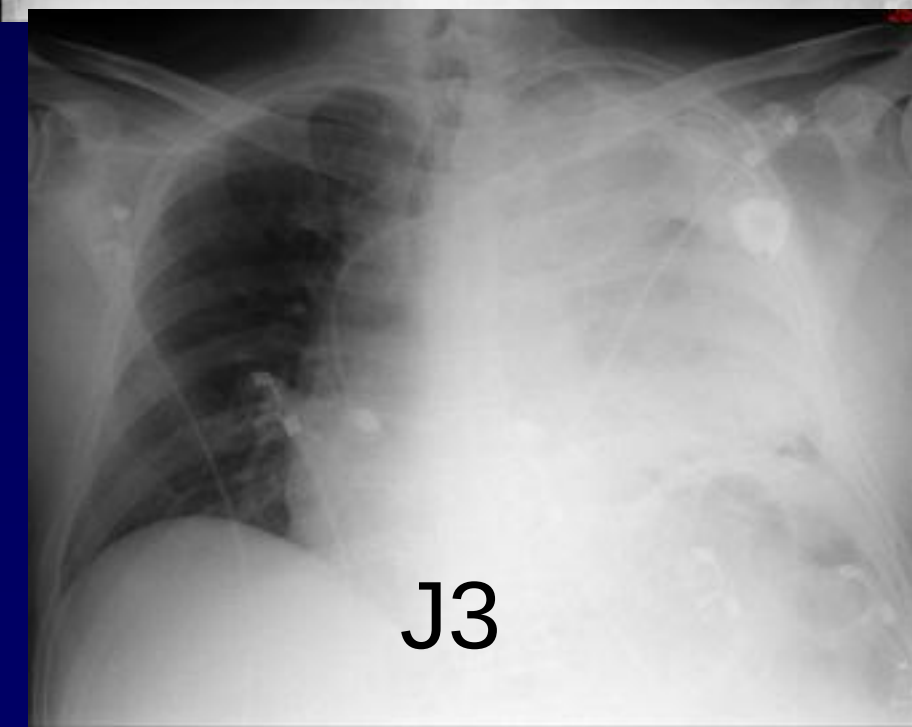

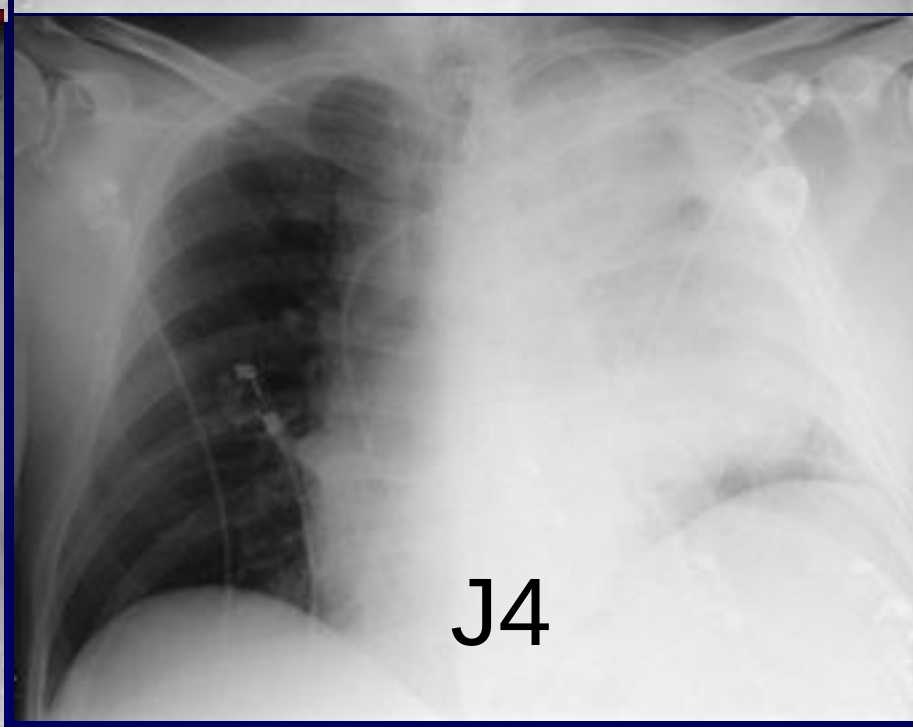

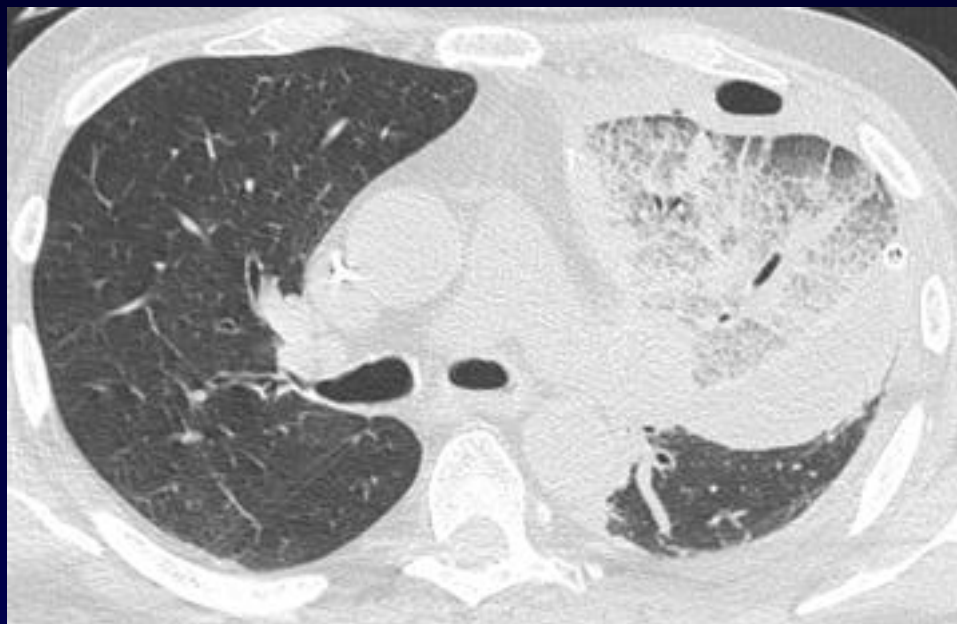

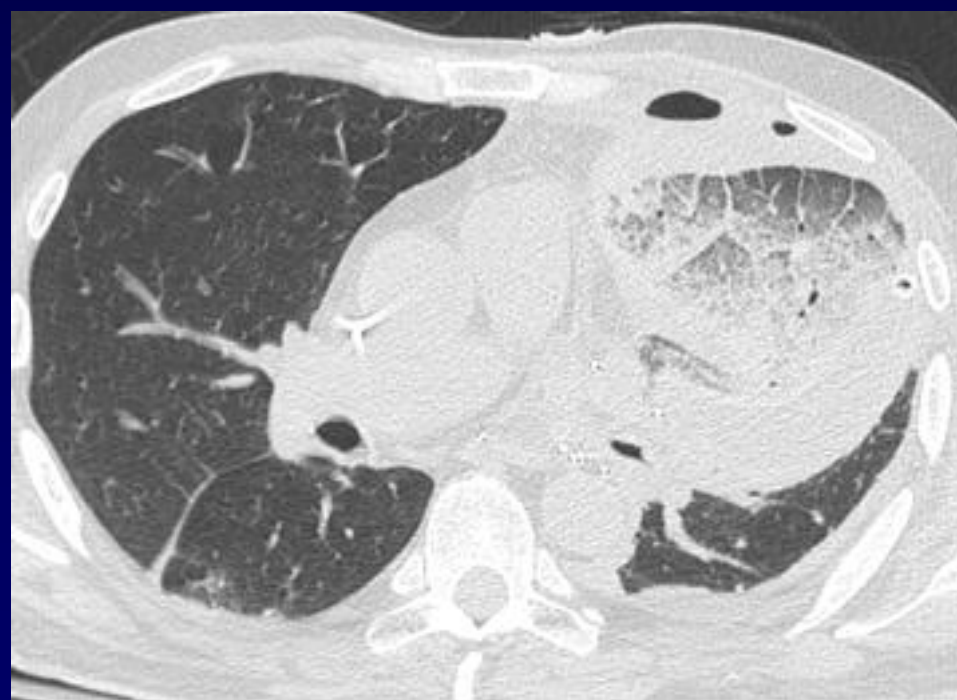

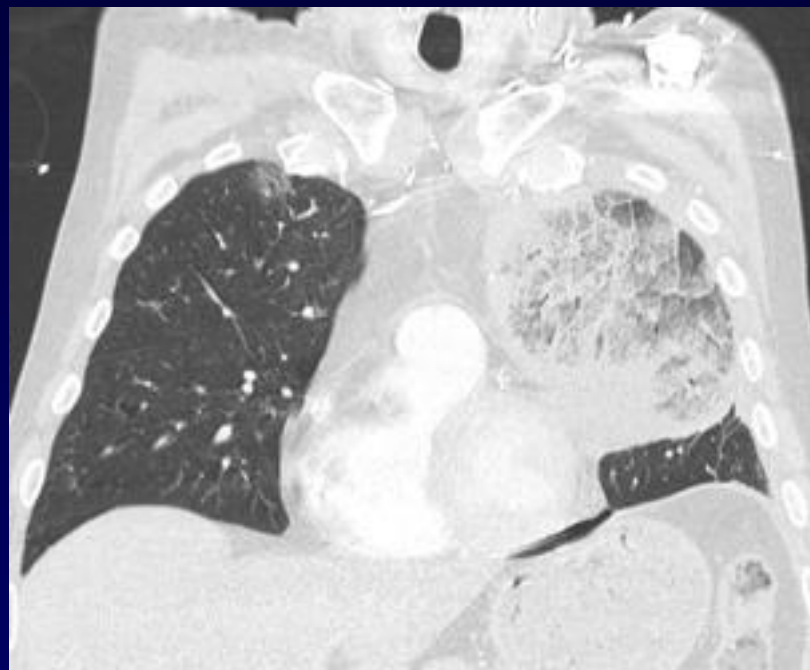

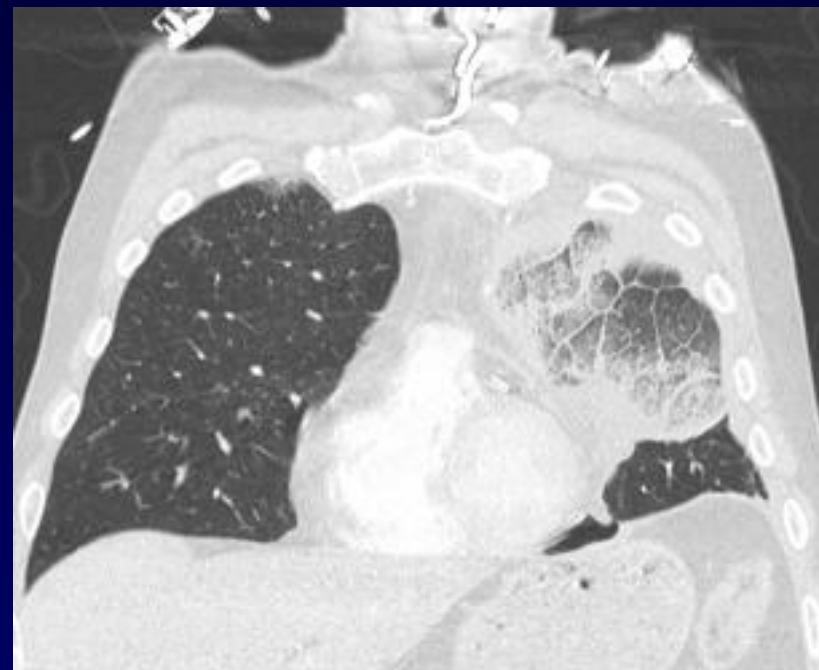

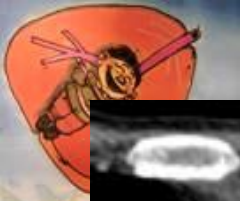

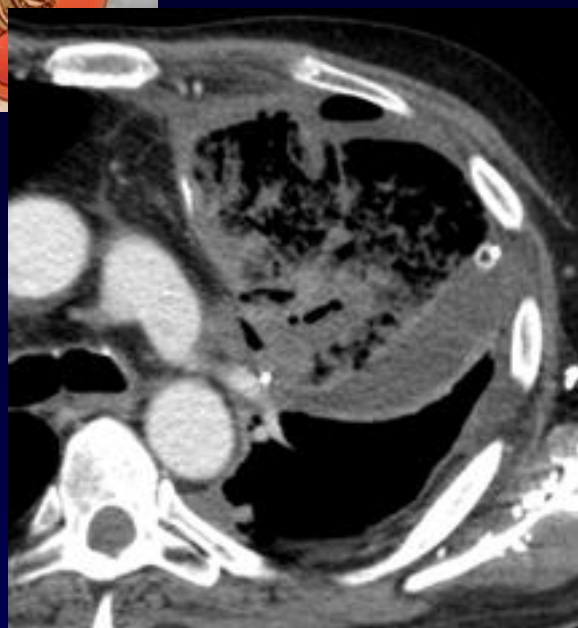

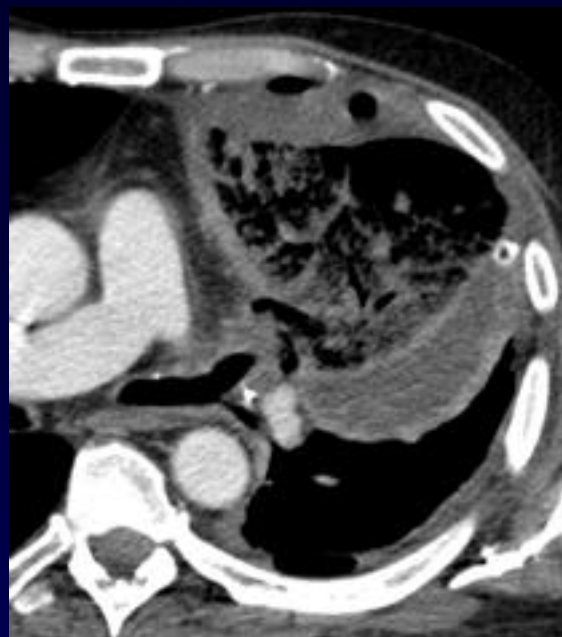

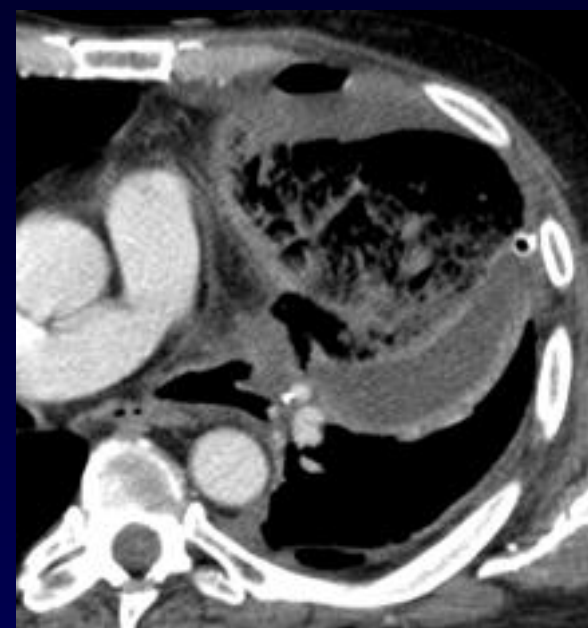

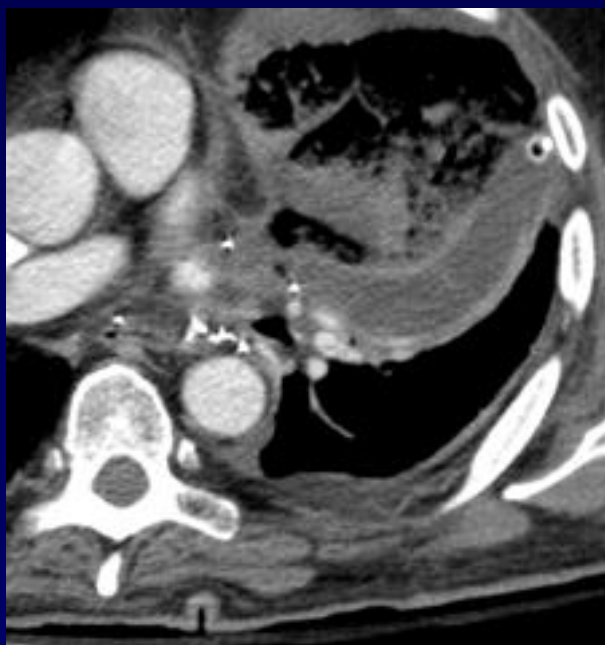

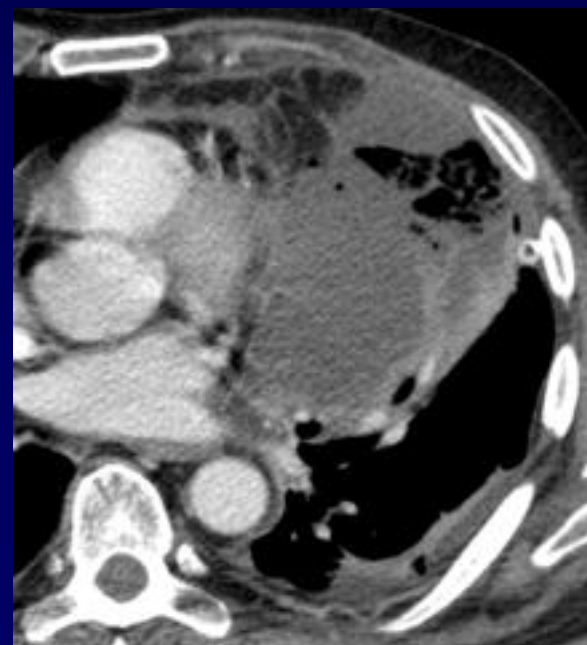

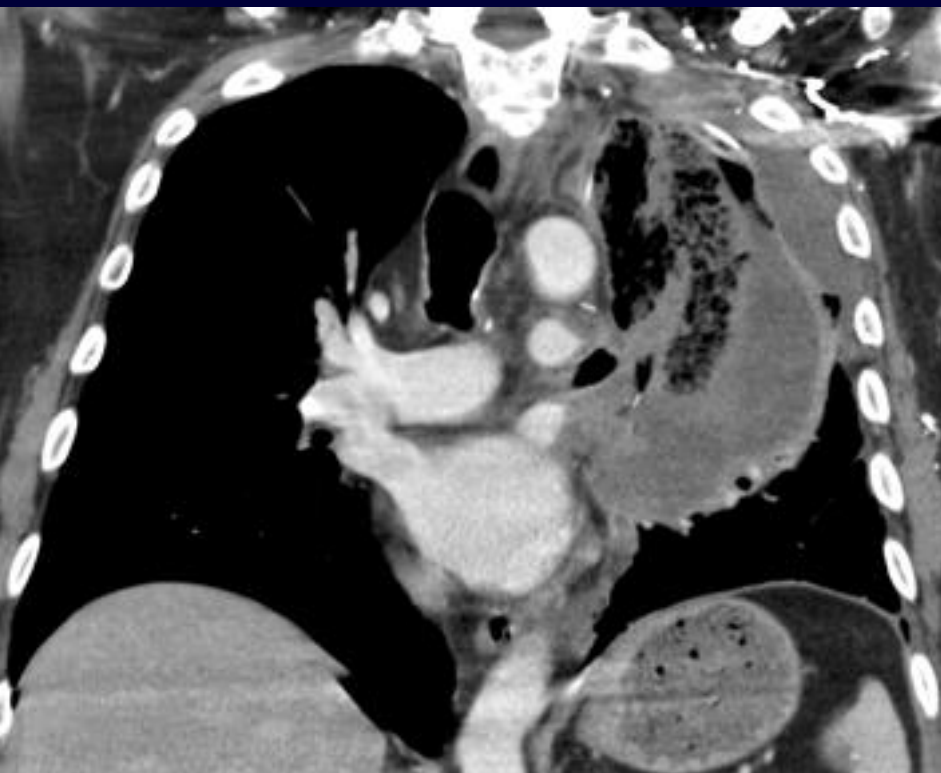

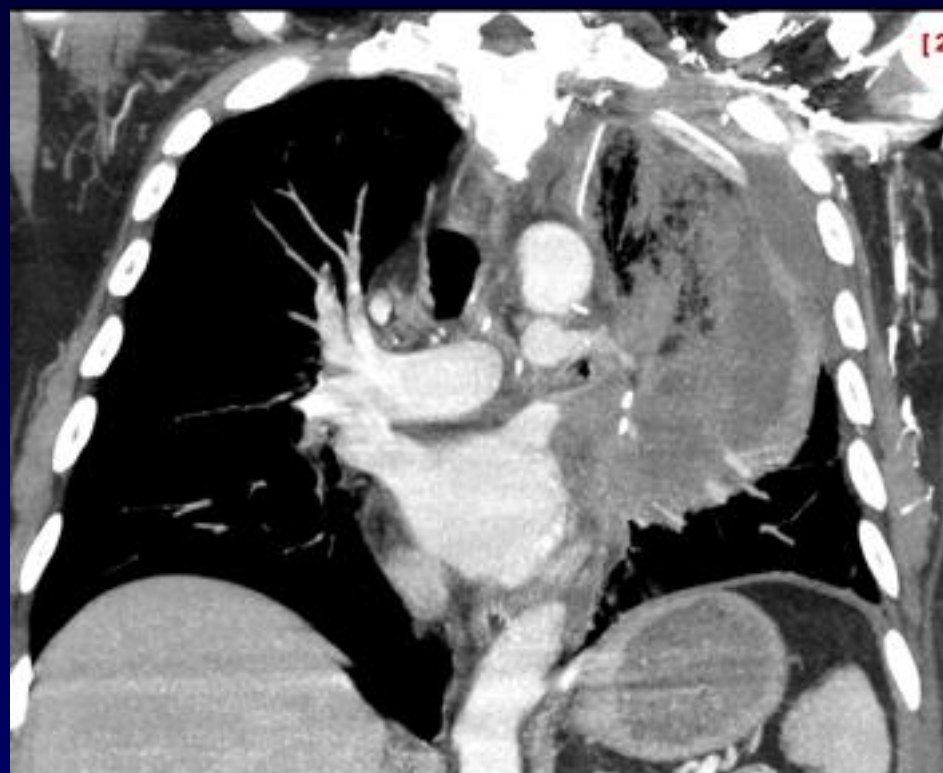

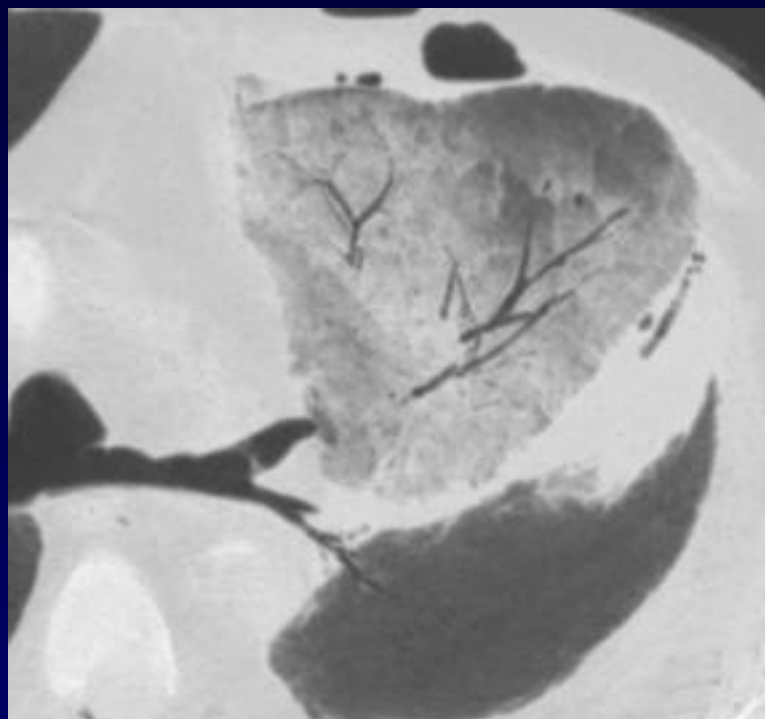

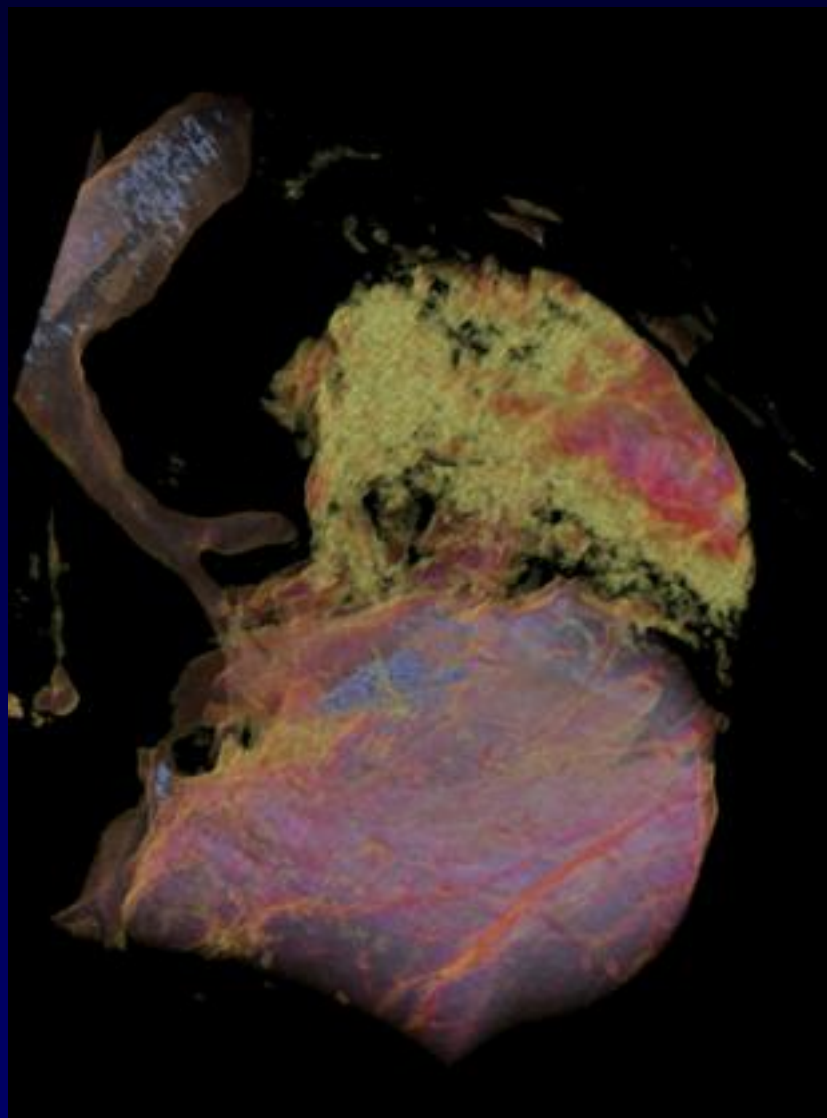

Diagnostic ?



Diagnostic ?

Torsion lobaire

Vs

Congestion sur plicature veineuse